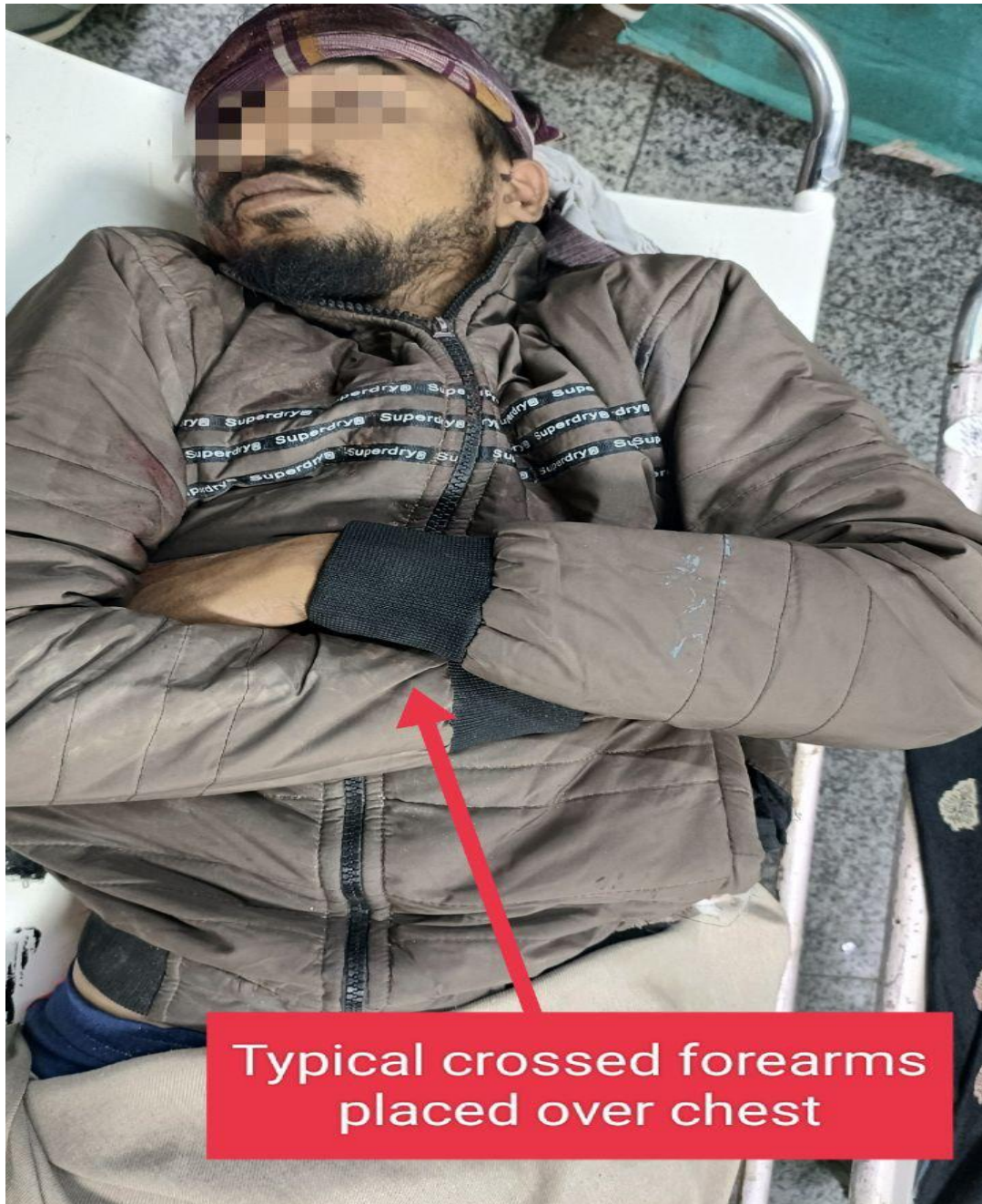




Typical crossed forearms
placed over chest



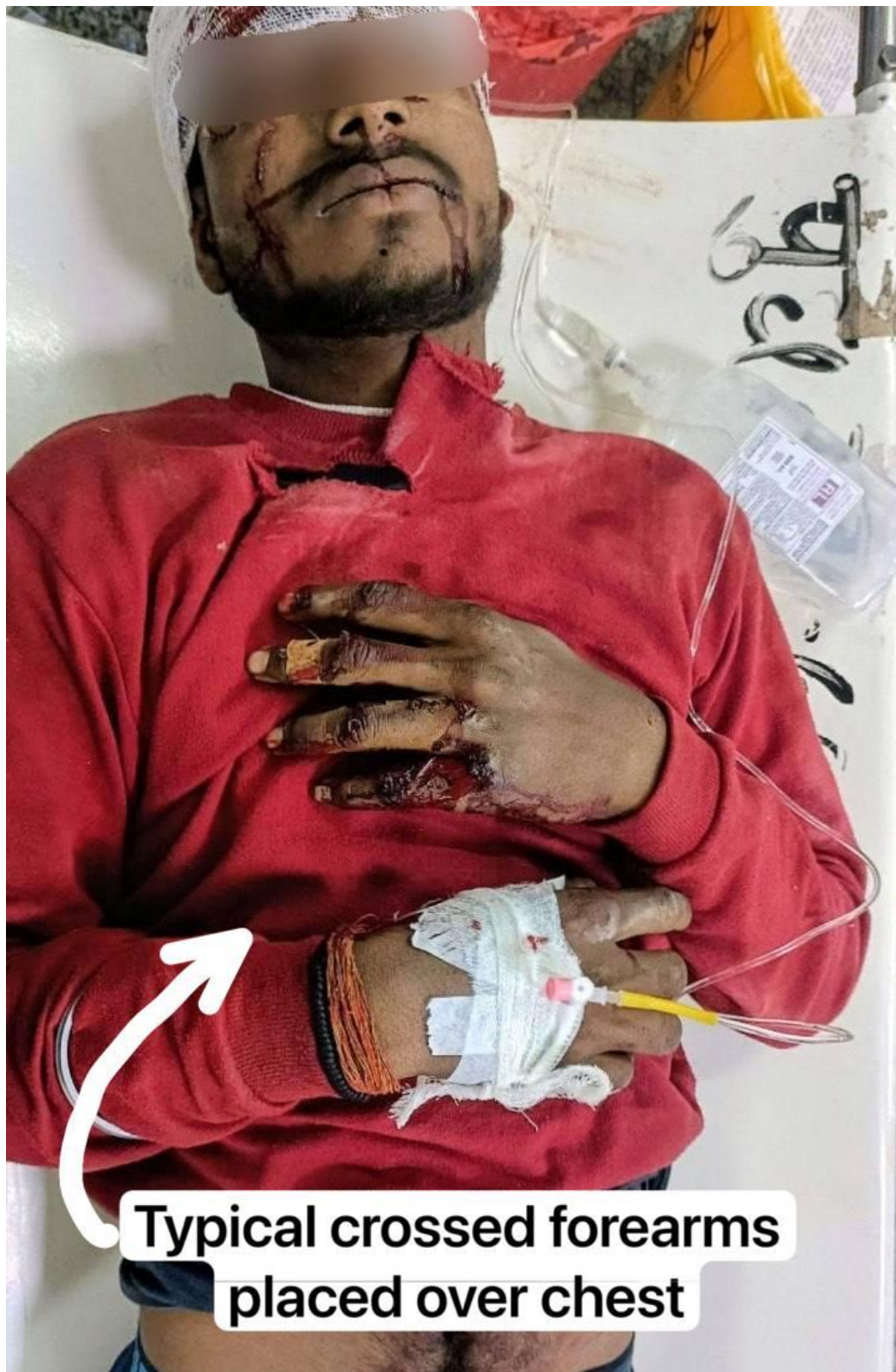

Fig. 1 and 2. Alcoholic patient with minor head injury showing characteristic postural sign of typically crossed forearms placed over chest while presenting in ER on stretcher